

Signalment and History

- Devi is a 6 months old female Boxer
- Up to date on vaccination and deworming
- Acute diarrhea for 10 days after eating garbage
 - In the stool: plastic bag pieces
 - mucous membranes are pale but otherwise healthy
- Symptomatic treatment but ...
 - Chronic diarrhea and deterioration of palor

Initial diagnostics

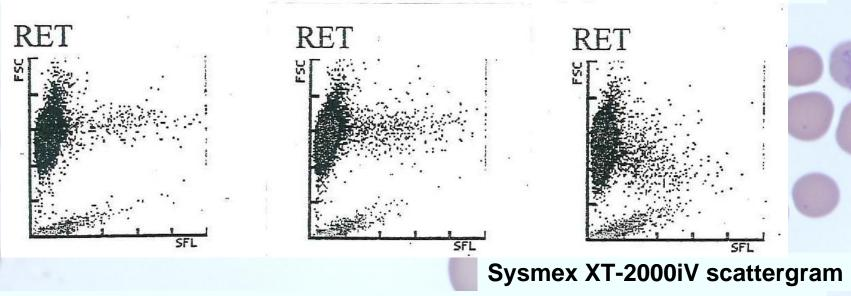

- Fecal flotation
 - Negative
- Abdominal x-rays
 - Diagnostic for generalized ileus
- Abdominal ultrasound
 - Suportive of colitis
- CBC
 - D1 : Hgb 12,4 g/dl, MCV 65,2 fl, MCH 22,6 g/dl, reticulocytes 0,0703.10⁶/μl
 - D15 : Hgb 11,9 g/dl, MCV 67,7 fl, MCH 23,2 g/dl, reticulocytes 0,1183.10⁶/μl
 - D30 : Hgb 10,2 g/dl, MCV 63,5 fl, MCH 20,9 g/dl, reticulocytes 0,1298.10⁶/μl

Diagnostics continued ...

- As diarrhea continued
 - With non specific treatment
- As hemoglobin concentration decreased

- On day 30, endoscopic evaluation and large intestinal biopsy
 - Histiocytic colitis

