A case of anemia in a young boxer

C. Trumel, A. Geffré, M. Ginder

Signalment and History

- Devi is a 6 months old female Boxer
- Up to date on vaccination and deworming
- Acute diarrhea for 10 days after eating garbage
 - In the stool: plastic bag pieces
 - mucous membranes are pale but otherwise healthy
- Symptomatic treatment but ...
 - Chronic diarrhea and deterioration of palor

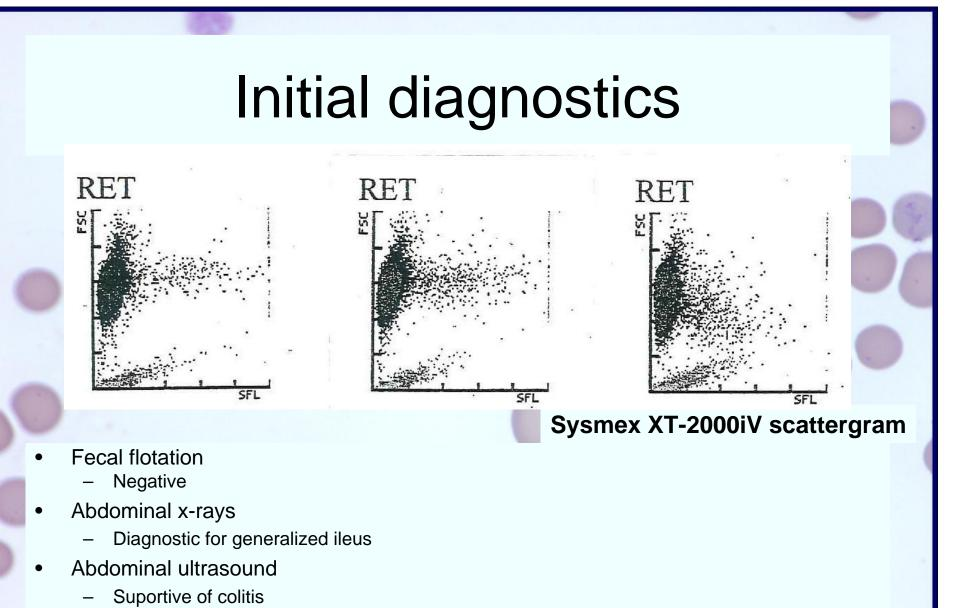

- CBC
 - D1 : Hgb 12,4 g/dl, MCV 65,2 fl, MCH 22,6 g/dl, reticulocytes 0,0703.10⁶/µl
 - D15 : Hgb 11,9 g/dl, MCV 67,7 fl, MCH 23,2 g/dl, reticulocytes 0,1183.10⁶/µl
 - D30 : Hgb 10,2 g/dl, MCV 63,5 fl, MCH 20,9 g/dl, reticulocytes 0,1298.10⁶/µl

Diagnostics continued ...

- As diarrhea continued
 - With non specific treatment
- As hemoglobin concentration decreased
- On day 30, endoscopic evaluation and large intestinal biopsy
 - Histiocytic colitis

What is the cause of the anemia ?

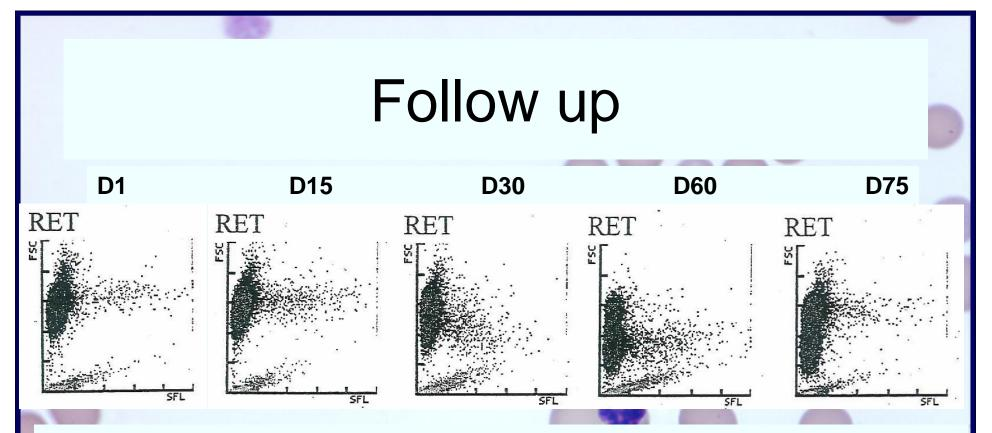

- Diarrhea resolved with specific treatment
- Anemia worsens and later improves with iron supplementation and resolution of diarrhea
 - D 60 : Hgb 7,4 g/dl, MCV 45,6 fl, MCH 13,9 g/dl, reticulocytes 0,1248.10⁶/µl
 - D75: Hgb 12,7 g/dl, MCV 51,0 fl, MCH 17,6 g/dl, reticulocytes 0,0643.10⁶/µl

The position of reticulocytes helps to predict the development of an iron deficiency anemia

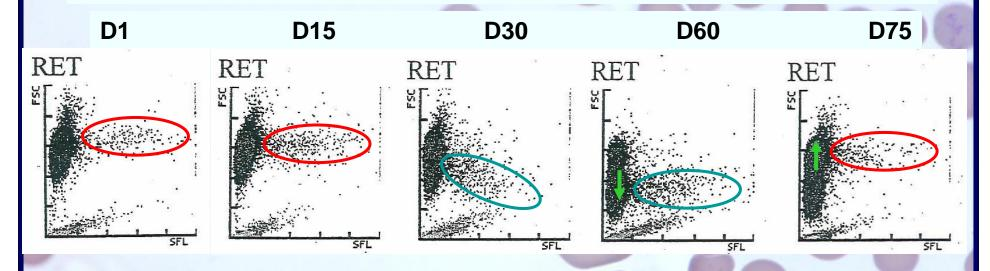

- Position of reticulocyte on the FSC axis of the RET scattergram of XT-2000iV
 - Size and hemoglobin content of reticulocytes
 - Low positioned reticulocytes are observed prior to MCV decrease
 - The position of reticulocytes could helps clinicians in diagnostic evaluation and treatment